

# CLINICAL SPECTRUM AND RADIOLOGICAL EVALUATION OF URINARY TRACT INFECTIONS IN CHILDREN PRESENTING TO A TERTIARY CARE HOSPITAL

Hina Parvaiz <sup>1</sup>, Nosheen Noor <sup>2\*</sup>, Rukhsana Aziz <sup>3</sup> and Zenab Rehman <sup>4</sup>

<sup>1</sup> Assistant Professor, Pediatric, Department, LRH-MTI. Email: hnprvz@gmail.com

<sup>2</sup> Assistant Professor, Radiology Department, LRH-MTI.

\*Corresponding Author Email: noshyyn@hotmail.com

<sup>3</sup> Assistant Professor, Radiology Department, LRH-MTI. Email: mahamsheikh2003@gmail.com

<sup>4</sup> Resident (FCPS II), Pediatric Department, LRH-MTI.

DOI: 10.5281/zenodo.11218692

## Abstract

**Objective:** To evaluate clinical spectrum and radiological findings in pediatric patients presenting with urinary tract infection. **Study design:** Cross sectional study. **Place and duration of study:** The study was carried out in Radiology and Pediatric departments of lady reading hospital, Peshawar from 1<sup>st</sup> January, 2023 to 31<sup>st</sup> July 2023. **Material and Methods:** A total of 114 children were included in the study. Urine samples of patients under three months of age were collected by suprapubic aspiration, while in the older children urine was collected by clean catch method or via catheter in catheterized children. All children and neonates having urine routine examination proven UTI were enrolled in the study. Data for this study were collected retrospectively from the Hospital Management Information System, specifically focusing on Urine Routine Examination and Urine Culture results. The radiological investigations included ultrasound of the renal tract, intravenous pyelography and micturating cystourethrogram. Clinical signs and symptoms of urinary tract infections, radiological findings, and the history of recurrent urinary tract infections, as well as any complications arising from this infection, were documented using separate questionnaires. **Results:** Data was collected from 114 patients according to inclusion and exclusion criteria. There was a nearly equal gender distribution, with approximately 52.6% males and 47.4% females. Age distribution was diverse, ranging from below 1 year to 7-16 years. Fever was a prevalent clinical symptom, observed in 57.0% of cases, while vomiting was documented in 16.7% of patients. Failure to thrive was reported in a minority of cases (12.3%), while abdominal pain was relatively common (31.6%). Edema, dysuria, hematuria, urinary urgency, urinary incontinence, and urinary retention were generally rare symptoms in this population. **Conclusion:** This study encompasses the diagnosis and management of pediatric UTIs, underscoring the importance of early detection, individualized treatment, and evidence-based guidelines. It contributes valuable insights to the field, while also recognizing the need for further research to enhance our understanding of this prevalent pediatric condition. Our suggestion is to evaluate all children presenting with UTI by ultrasonography and the already established guidelines regarding imaging in UTI in children should be reconsidered.

**Keywords:** Urinary Tract Infection, Pediatric Population, Ultrasound, IVU, MCUG.

## INTRODUCTION

Urinary tract infection (UTI) is a significant source of morbidity in children and one of the frequent causes of bacterial infection of children. Overall, the prevalence varies from 6-8% among childhood peaking in infants, toddlers and adolescents.<sup>1</sup> About 7% girls and 2% boys develop urinary tract infections by 6 years of age.<sup>2</sup> It causes serious bacterial infections in infants below 3 months of age that is why, evaluation for urinary tract infections is recommended in all infants below 3 months of age.<sup>2</sup>

About 30% children will get another urinary tract infection 6 to 12 months after initial episode.<sup>3</sup> UTI can be divided into febrile or upper urinary tract infection and afebrile urinary tract infection or lower urinary tract infection<sup>4</sup> and the cause of recurrence is usually vesicoureteral reflux and bladder and bowel dysfunction<sup>1</sup> or urinary tract

malformations.<sup>4</sup> Urinary tract infections may be complicated by renal abscess, acute kidney injury or sepsis, renal scarring, hypertension and end stage renal disease in long run.<sup>2</sup>

Young children with UTI present with nonspecific symptoms like vomiting, abdominal pain, irritability, poor feeding, increased urinary frequency and dysuria or hematuria. Children below 2 years may have vomiting, failure to thrive, diarrhea, sepsis and pyrexia of unknown origin.<sup>5</sup> E. coli, Klebsiella, Staph aureus, Pseudomonas, Proteus, enterococcus and Enterobacter are different causative organisms involved in causing UTI but E. coli accounts for about 85-90% of cases.<sup>3,4</sup>

Urinary tract infection in young children is a significant source of imaging in young children. Ultrasound being a non-invasive and readily available modality remains the first line investigation to assess renal and bladder morphology, congenital anomalies, renal scarring,<sup>5</sup> pelviureteric junction (PUJ) obstruction, vesicoureteral reflux and non-refluxing megaureter.<sup>6</sup>

Ultrasound is free of ionizing radiation and first line imaging recommended in young children with first episode of UTI and those presenting with recurrent UTI<sup>3,6,7</sup>. 20% children have anomalies of urinary tract 75% of which get picked up on ultrasound.<sup>6,7</sup>

Voiding cystourethrogram (VCUG) also known as micturating cystourethrogram (MCUG) is indicated in children with first febrile UTI, in those having abnormality detected on renal and bladder ultrasound, atypical bacteria on culture, complicated UTI or renal scarring. It is ideal to grade the vesicoureteral reflex and to detect posterior urethral valves (PUV).<sup>3,7</sup>

Intravenous pyelography (IVP), Tc-99m Dimercaptosuccinic Acid (DMSA) scan and CT/ MRI intravenous pyelography are other imaging modalities which are performed when indicated.<sup>7</sup>

Our study aims to look for radiological findings in the children with urinary tract infection and to determine the importance of doing imaging in the children with UTI. It will help us to address the common issues of younger children not getting proper treatment due to lack of proper and timely diagnosis of the underlying pathology which can lead to serious and detrimental consequences.

### **Objective:**

To evaluate clinical spectrum and radiological findings in pediatric patients presenting with urinary tract infection.

## **MATERIAL AND METHODS**

This Cross-sectional study was conducted in the Pediatric and Radiology Departments of Lady Reading Hospital, which is a tertiary care hospital, from January 1<sup>st</sup> to July 31<sup>st</sup> 2023. The study was commenced after approval from Institutional Ethical Board. Informed consent was taken from parents where needed. The sample size was determined by using single population proportion formula from Open Epi version 3.01 and from the previous literature which showed prevalence of 8%<sup>1</sup>. The sample size of 114 was calculated using 95% confidence interval, 5% margin of error and prevalence of 8%.<sup>1</sup>

### **Sampling Technique:**

Urine sample was collected under 3 months of age by suprapubic aspiration method. In older children urine was collected by clean catch method or via catheter in catheterized children. All children and neonates having Urine Routine Examination (R/E) proven UTI were enrolled in the study.

### **Inclusion Criteria:**

All the children with symptoms and signs of urinary tract infections like fever, vomiting, lethargy, feeding problem, abdominal pain, failure to thrive, dysuria, hematuria and urinary incontinence were included in the study.

### **Exclusion Criteria:**

Children having any dysmorphism or syndromic features, meningomyelocele, cerebral palsy, neurodegenerative disorders were excluded from study.

### **Data Collection Procedure:**

Data for this study were collected retrospectively from the Hospital Management Information System (HMIS), specifically focusing on Urine R/E and Urine culture results. Clinical signs and symptoms of urinary tract infections, radiological findings, and the history of recurrent UTI, as well as any complications arising from UTI, were documented using separate questionnaires.

In the study, children with more than 105 cell counts on urine R/E were considered to have a UTI. Urine cultures were performed in children who experienced a second UTI after receiving treatment for the first episode or those with a history of repeated UTI episodes that showed evidence of reflux. Furthermore, ultrasound examinations were conducted for all children who tested positive for UTI in their urine R/E results. MCUG was carried out for children with a history of recurrent UTI, detection of atypical bacteria on blood culture, or indications of hydronephrosis and hydroureter as observed on ultrasound. In cases where congenital anomalies, strictures, scars, or stones were suspected in the urinary tract, IVP was performed.

### **Data Analysis:**

Data was analyzed using SPSS v27.0. The statistical analysis involved descriptive statistics to summarize clinical signs and symptoms and radiological findings of children presenting with UTI. Statistical significance was determined at  $p < 0.05$ .

## **RESULTS**

Data was collected from 114 patients according to inclusion and exclusion criteria. There was a nearly equal gender distribution, with approximately 52.6% males and 47.4% females among all children presenting with UTI.

Fever was most prevalent clinical symptom, observed in 57.0% of all the cases, followed by abdominal pain 31.6% of cases, while vomiting was present in 16.7% of patients and failure to thrive is reported in 12.3%.

Table 01 presents a comprehensive overview of the study population's demographic composition and clinically specific and non-specific symptoms of urinary tract infections, which is essential for understanding the characteristics of individuals being evaluated for urinary tract-related conditions.

**Table 01: Demographic and clinical parameters of patients**

Age Groups (years)		<1	1-5	6-10	11-16	p-value
Gender	male	23.30%	21.70%	28.30%	26.70%	0.69
	female	16.70%	29.60%	29.60%	24.10%	
<b>Symptoms</b>						
Fever		21.50%	29.20%	21.50%	27.70%	0.24
vomiting		42.10%	15.80%	15.80%	26.30%	0.05
failure to thrive		71.40%	21.40%	7.10%	0.00%	<0.001
Abdominal pain		5.60%	25.00%	44.40%	25.00%	0.01
Edema		16.70%	50.00%	33.30%	0.00%	0.36
Dysuria		12.50%	12.50%	37.50%	37.50%	0.34
Hematuria		0.00%	0.00%	42.90%	57.10%	0.07
Urinary Urgency		0.00%	8.30%	41.70%	50.00%	0.04
Urinary incontinence		0.00%	0.00%	60.00%	40.00%	0.2
Urinary retention		100.00%	0.00%	0.00%	0.00%	0.007
Diarrhea		37.50%	37.50%	6.30%	18.80%	0.05
Pyrexia of unknown origin		0.00%	25.00%	50.00%	25.00%	0.38
Sepsis		100.00%	0.00%	0.00%	0.00%	<0.001

Table 02 presents the distribution of diagnostic findings among the study population. The majority of patients (70.2%) had normal study results and the majority were among 1-5 years of age. Hydronephrosis and hydroureter was predominant finding in children below 1 year of age. Cystitis was mainly present in females (16.7%) and mainly older children from 6-10 years of age. Unilateral hydronephrosis was mainly reported in males (66.7%) and majority of them were older children 11-15 years of age with frequency of 55.6% in that age group. Normal ultrasound study was reported in 65% males and 75.9% females and predominantly in children between 1-5 years of age (31.3%).

**Table 02: USG findings in all selected patients**

Ultrasonography Report	Frequency
Normal study	70.2%
Hydronephrosis and hydroureter	1.8%
Cystitis	14.9%
Calculi	2.6%
Unilateral hydronephrosis	7.9%
Fused renal ectopia	0.9%
Puj obstruction	0.9%
Horse shoe kidney	0.9%

Table 03 shows results of MCUG and DMSA scans. In terms of recurrent UTIs, 9.6% of patients had a history of recurrent UTIs. Urine cultures were performed among children who had recurrent UTIs.

Among the urine culture reports E. coli was frequently identified pathogen followed by Enterobacter. For MCUG, a small percentage had normal findings (0.9%), and reflux was observed in 1.8% of cases, while in the majority of cases (97.4%), MCUG was not done.

In the case of DMSA scans, 0.9% showed normal results, with the majority (99.1%) not undergoing DMSA scans. These additional diagnostic findings provide insights into the history of UTIs and the use of imaging techniques in the study population.

**Table 03: MCUG and DMSA**

Imaging Studies	Frequency
<b>MCUG</b>	
Normal	0.9%
Reflux	1.8%
Not Done	97.4%
<b>DMSA</b>	
Normal	0.9%
Not Done	99.1%



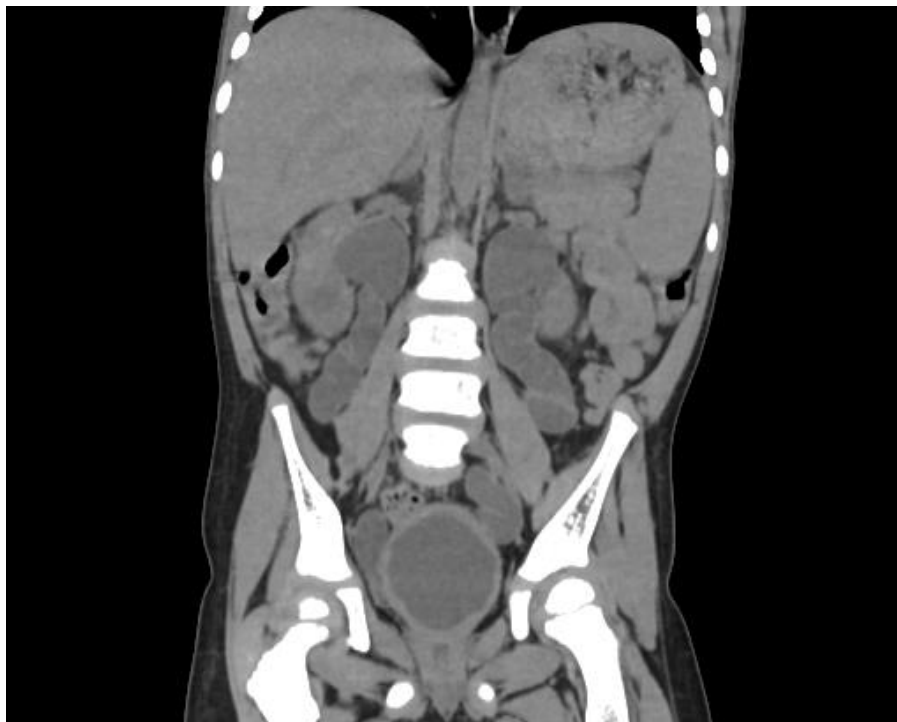

**Figure 1: Bilateral dilated renal pelvis and dilated tortuous ureters on CT KUB of a 4 years old male.**

## DISCUSSION

Our study delves into the key findings and their implications in the context of urinary tract infections in pediatric patients. UTI in children are common and they should be diagnosed and treated promptly so as to prevent complications like renal scarring and chronic kidney disease.<sup>8</sup>

The prevalence of UTI varies according to the age of the child being more common in infants, toddlers and then adolescents<sup>9</sup>. In infancy UTI are more frequent in boys than girls.<sup>10</sup> In our study males and females were equally affected similar to study done by Tullus et al<sup>11</sup>, while in another study done in Pakistan by Rehman et al, affected females were reported to be 90.4%. According to Rehman et al fever was present in 91% cases whereas according to our results fever was present in 57% of all cases.<sup>8</sup>

Among children below 1 year of age signs and symptoms of urinary tract infection are unspecified. While Leung et al, reported that pyrexia of unknown origin is most common in children below 2 years of age, whereas in older children fever, pain abdomen, dysuria, urinary frequency and urgency are seen.<sup>12</sup>

The frequency of febrile UTI was higher in males in our study while in study done by Daniel et al, the frequency of febrile UTI in females was much higher, and children with febrile UTI were among younger age group.<sup>10</sup> They reported fever as main symptom (63.4%). The symptoms specific to urinary tract infection like pain abdomen, dysuria, hematuria was present in 16.4% cases. Nonspecific symptoms of UTI like loss of appetite (17.9%), abdominal pain (14.2%), vomiting (11.3%), loose stools (11.3%) and lethargy (6.7%) were present in younger age group<sup>10</sup>

PUJ obstruction and hydronephrosis can present throughout childhood, abdominal pain, hematuria, abdominal mass, renal stones and urinary tract infections are their common presenting complaints.<sup>13</sup>

Sutyandi et al reported cystitis, hydronephrosis and hydroureter as their main findings and their frequencies were higher when compared to our results being 19.2%, 42.1% and 11.5% respectively.<sup>14</sup>

Notably, our study identified a subset of patients (9.6%) with a history of recurrent UTIs<sup>15</sup>. This finding underscores the clinical significance of recognizing recurrent UTIs as they can impact the health and quality of life of affected children. The diagnostic imaging results, particularly the MCUG and DMSA scans, reveal important insights<sup>16</sup>. While a small percentage of patients exhibited reflux and normal findings, there was a notable proportion where these imaging modalities were not conducted (97.4% for MCUG and 99.1% for DMSA)<sup>17,18,19</sup>. This suggests the need for a risk-stratified approach to imaging in pediatric UTIs, aligning with current guidelines and minimizing unnecessary radiation exposure<sup>20,21,22</sup>.

Microbial culture results highlighted the presence of pathogens like *E. coli* and *Enterobacter*. These findings emphasize the importance of targeted antibiotic therapy and the need to monitor antimicrobial resistance patterns<sup>23,24,25</sup>. In considering the broader context, the study's results should be seen as a contribution to the existing body of knowledge on pediatric UTIs, allowing for comparative analyses with other studies<sup>25,26,27</sup>. Nevertheless, the study does have limitations, including its relatively small sample size and potential selection bias, which may affect the generalizability of the findings. Future research in this field should aim for larger-scale investigations and longitudinal studies to further elucidate the complexities of pediatric UTIs and guide evidence-based clinical practices.

## CONCLUSION

This study encompasses the diagnosis and management of pediatric UTIs, underscoring the importance of early detection, individualized treatment, and evidence-based guidelines. It contributes valuable insights to the field, while also recognizing the need for further research to enhance our understanding of this prevalent pediatric conditions. Our suggestion is to evaluate all children presenting with UTI by ultrasonography and the already established guidelines regarding imaging in UTI in children should be reconsidered.

### Author's Contribution:

**Concept & Design of Study:** Hina Parvaiz, Nosheen Noor

**Data collection:** Nosheen Noor, Hina Parvaiz, Zenab Rehman

**Drafting:** Nosheen Noor, Hina Parvaiz

**Data Analysis:** Hina Parvaiz, Zenab Rehman

**Revisiting Critically:** Nosheen Noor, Hina Parvaiz, Rukhsana Aziz

**Final Approval of version:** Hina Parvaiz, Nosheen Noor

## References

- 1) Kaufman J, Temple-Smith M, Sanci L Urinary tract infections in children: an overview of diagnosis and management *BMJ Paediatrics Open* 2019;**3**:e000487. doi: 10.1136/bmjpo-2019-000487
- 2) Veauthier B, Miller MV. Urinary Tract Infections in Young Children and Infants: Common Questions and Answers. *Am Fam Physician*. 2020 Sep 1;102(5):278-285. PMID: 32866365
- 3) Mattoo TK, Shaikh N, Nelson CP. Contemporary management of urinary tract infection in children. *Pediatrics*. 2021 Feb 1;147(2).
- 4) Tullus K, Shaikh N. Urinary tract infections in children. *The Lancet*. 2020 May 23;395(10237):1659-68.
- 5) Bhattacharya B, Di Muzio B, Luijckx T, Pediatric urinary tract infection. Reference article, Radiopaedia.org (Accessed on 18 May 2023) <https://doi.org/10.53347/rID-10139>
- 6) Jothilakshmi K, Vijayaraghavan B, Paul S, Matthai J. Radiological evaluation of the urinary tract in children with urinary infection. *Indian J Pediatr*. 2001 Dec;68(12):1131-3. doi: 10.1007/BF02722929. PMID: 11838567.
- 7) Mohammad, S.A., Rawash, L.M. & AbouZeid, A.A. Imaging of urinary tract in children in different clinical scenarios: a guide for general radiologists. *Egypt J Radiol Nucl Med* **52**, 205 (2021). <https://doi.org/10.1186/s43055-021-00584-0>
- 8) Anis-ur-Rehman, Jahanzeb M, Siddiqui TS, Idris M. Frequency and clinical presentation of UTI among children of Hazara Division, Pakistan. *J Ayub Med Coll Abbottabad*. 2008 Jan-Mar;20(1):63-5. PMID: 19024189.
- 9) Kaufman J, Temple-Smith M, Sanci L. Urinary tract infections in children: an overview of diagnosis and management. *BMJ Paediatr Open*. 2019 Sep 24;3(1):e000487. doi: 10.1136/bmjpo-2019-000487. PMID: 31646191; PMCID: PMC6782125.
- 10) Daniel M, Szymanik-Grzelak H, Sierdziński J, Podsiadły E, Kowalewska-Młot M, Pańczyk-Tomaszewska M. Epidemiology and Risk Factors of UTIs in Children-A Single-Center Observation. *J Pers Med*. 2023 Jan 10;13(1):138. doi: 10.3390/jpm13010138. PMID: 36675799; PMCID: PMC9865477.
- 11) Tullus K, Shaikh N. Urinary tract infections in children. *Lancet*. 2020 May 23;395(10237):1659-1668. doi: 10.1016/S0140-6736(20)30676-0. PMID: 32446408.
- 12) Leung AKC, Wong AHC, Leung AAM, Hon KL. Urinary Tract Infection in Children. *Recent Pat Inflamm Allergy Drug Discov*. 2019;13(1):2-18. doi: 10.2174/1872213X13666181228154940. PMID: 30592257; PMCID: PMC6751349.
- 13) Bilge I. Symptomatology and Clinic of Hydronephrosis Associated With Uretero Pelvic Junction Anomalies. *Front Pediatr*. 2020 Sep 30;8:520. doi: 10.3389/fped.2020.00520. PMID: 33102401; PMCID: PMC7554633.
- 14) Sutyandi SA, Nilawati GA, Mahakrishna BN, Setiyawan IM. Clinical and laboratory features of urinary tract infection in hospitalized children. *Intisari Sains Medis*. 2023 Oct 3;14(3):966-70.
- 15) Kumar, B. H., Krishnamurthy, S., Chandrasekaran, V., Jindal, B., & Ananthakrishnan, R. (2019). Clinical spectrum of congenital anomalies of kidney and urinary tract in children. *Indian Pediatrics*, 56, 566-570.
- 16) El-Ghar, M. A., Farg, H., Sharaf, D. E., & El-Diasty, T. (2021). CT and MRI in urinary tract infections: a spectrum of different imaging findings. *Medicina*, 57(1), 32.
- 17) Shakoor, J., Akhtar, N., Perveen, S., Zafar, G. M., Chaudhry, A., & Hafeez, F. (2020). Clinical and morphological spectrum of congenital anomalies of kidney and urinary tract (cakut)-a tertiary care center experience. *Pakistan Armed Forces Medical Journal*, 70(5).

- 18) Shrestha, L. B., Baral, R., Poudel, P., & Khanal, B. (2019). Clinical, etiological and antimicrobial susceptibility profile of pediatric urinary tract infections in a tertiary care hospital of Nepal. *BMC pediatrics*, 19, 1-8.
- 19) Piso, R. J., Käch, R., Pop, R., Zillig, D., Schibli, U., Bassetti, S., ... & Egli, A. (2017). A cross-sectional study of colonization rates with methicillin-resistant *Staphylococcus aureus* (MRSA) and extended-spectrum beta-lactamase (ESBL) and carbapenemase-producing Enterobacteriaceae in four Swiss refugee centres. *PLoS one*, 12(1), e0170251.
- 20) Acharya, N. C., Sahoo, S., Routray, S. P., & Mohanty, J. N. (2021). Urinary Tract Infection Profile in Pediatric Patients: A Clinicobacteriological and Radiological Analysis. *Annals of the Romanian Society for Cell Biology*, 14406-14410.
- 21) Carbonell, C., Rodríguez-Alonso, B., López-Bernús, A., Almeida, H., Galindo-Pérez, I., Velasco-Tirado, V., ... & Belhassen-García, M. (2021). Clinical spectrum of schistosomiasis: an update. *Journal of Clinical Medicine*, 10(23), 5521.
- 22) Odoki, M., Almustapha Aliero, A., Tibyangye, J., Nyabayo Maniga, J., Wampande, E., Drago Kato, C., ... & Bazira, J. (2019). Prevalence of bacterial urinary tract infections and associated factors among patients attending hospitals in Bushenyi district, Uganda. *International journal of microbiology*, 2019.
- 23) Rosanio, F. M., Di Candia, F., Occhiati, L., Fedi, L., Malvone, F. P., Foschini, D. F., ... & Mozzillo, E. (2022). Wolfram syndrome type 2: A systematic review of a not easily identifiable clinical spectrum. *International journal of environmental research and public health*, 19(2), 835.
- 24) Balasubramanian, S., Kuppaswamy, D., Padmanabhan, S., Chandramohan, V., & Amperayani, S. (2018). Extended-spectrum beta-lactamase-producing community-acquired urinary tract infections in children: chart review of risk factors. *Journal of global infectious diseases*, 10(4), 222.
- 25) Janda, A., Eder, K., Fressle, R., Geweniger, A., Diffloth, N., Heeg, M., ... & Elling, R. (2020). Comprehensive infectious disease screening in a cohort of unaccompanied refugee minors in Germany from 2016 to 2017: a cross-sectional study. *PLoS medicine*, 17(3), e1003076.
- 26) Oliveira, E. A., & Mak, R. H. (2020). Urinary tract infection in pediatrics: an overview. *Jornal de pediatria*, 96, 65-79.
- 27) Gupta, K., Grigoryan, L., & Trautner, B. (2017). Urinary tract infection. *Annals of internal medicine*, 167(7), ITC49-ITC64.